

RESPIRATORY SYSTEM

Intersting case from Thailand
Kanyaprin Bhummichitra, MD

Clinical history

- A Thai male ,50 years old
- Symptom : Dysnea ,cough without fever for 1 week and sudden respiratory failure for 1 day
- Investigation : Bronchial washing cytology



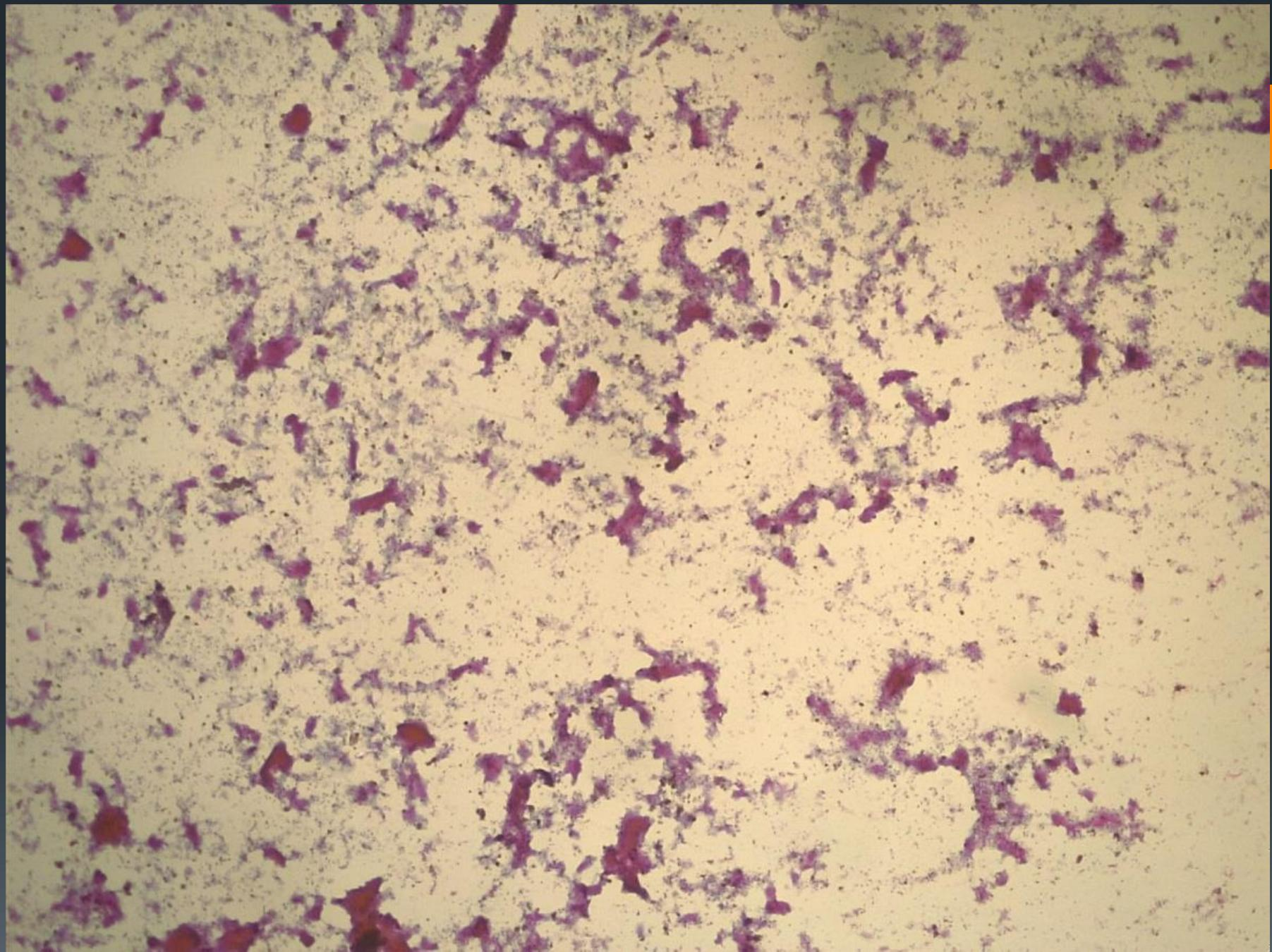

2X



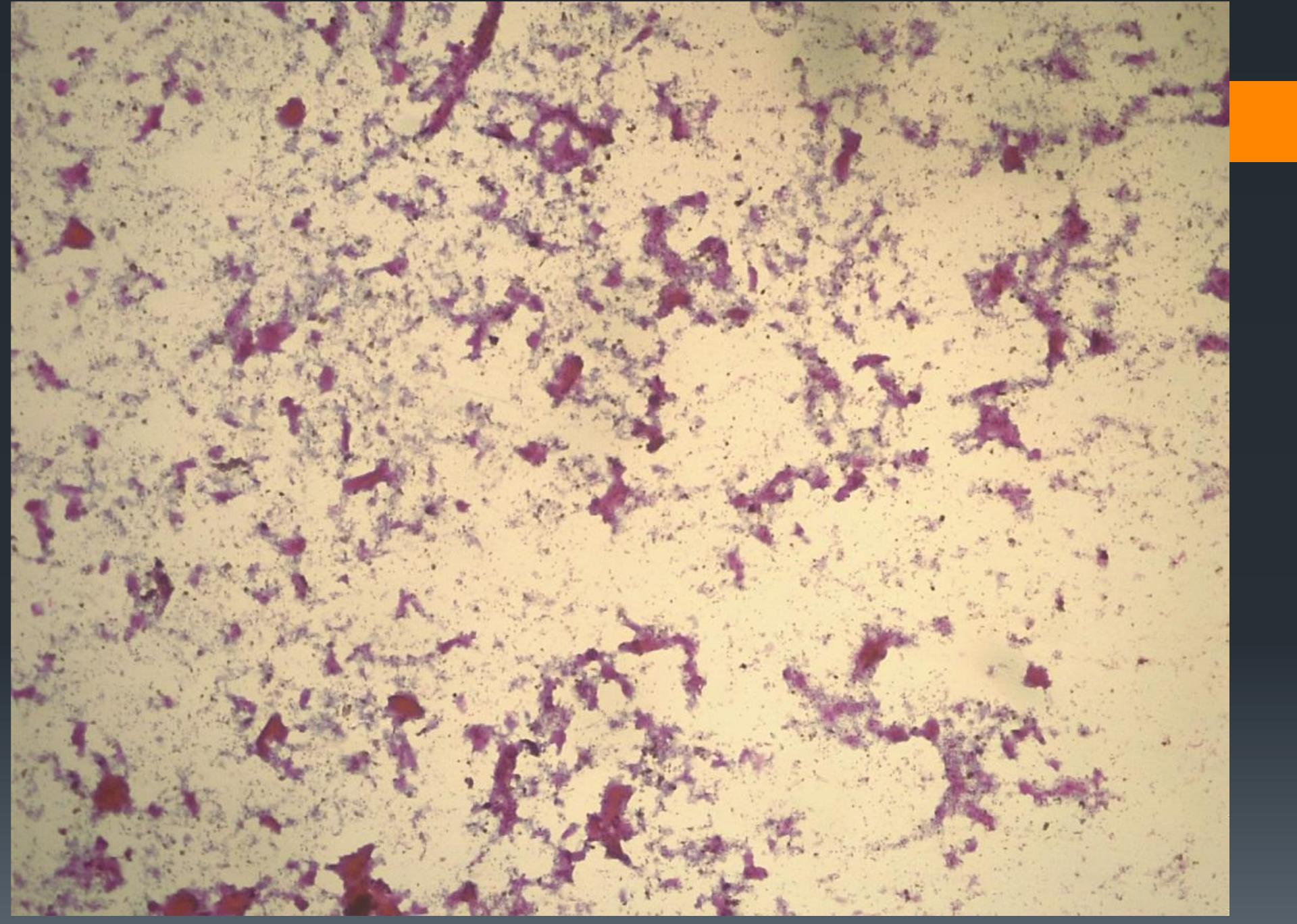

2X



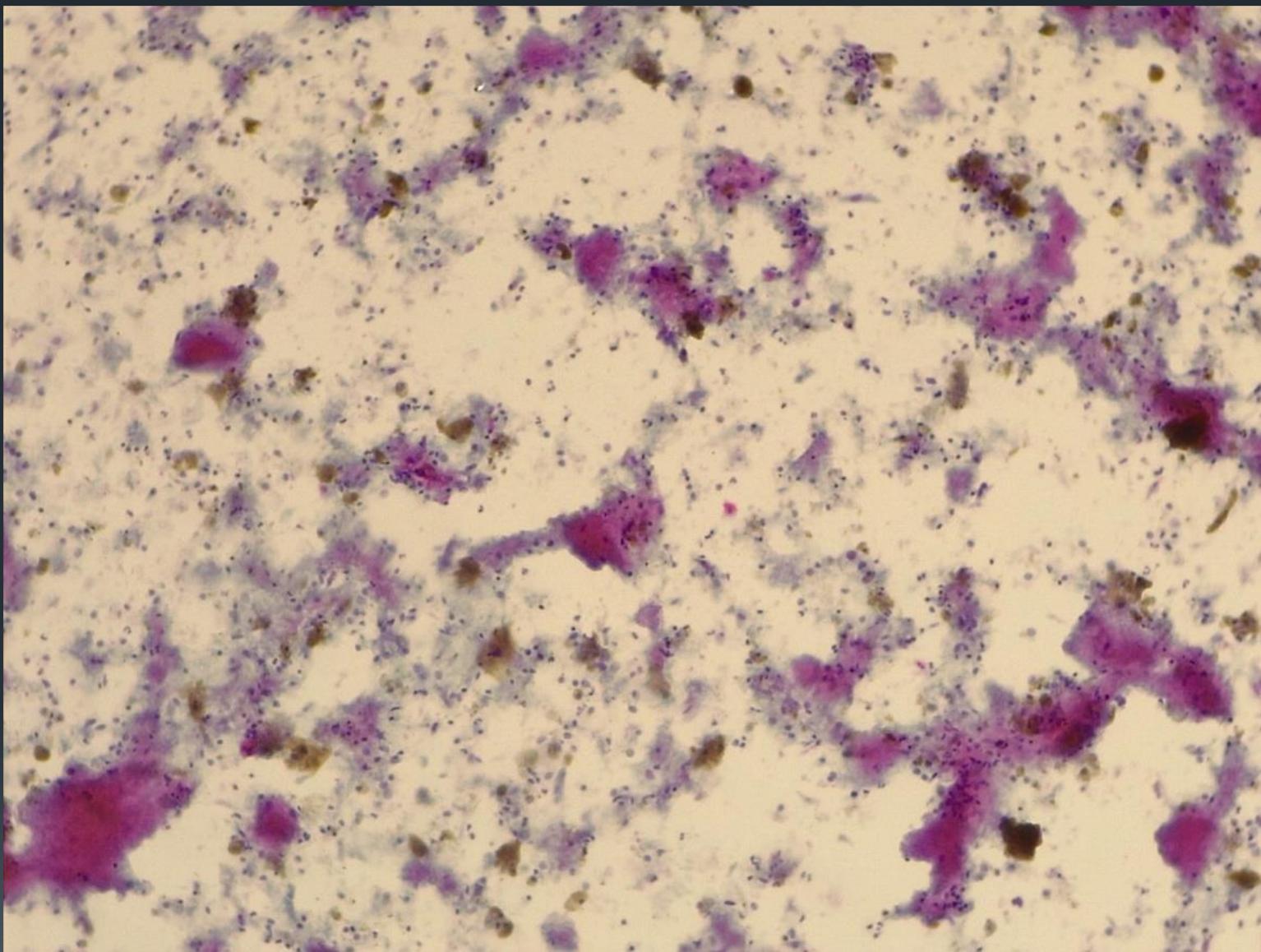

4X



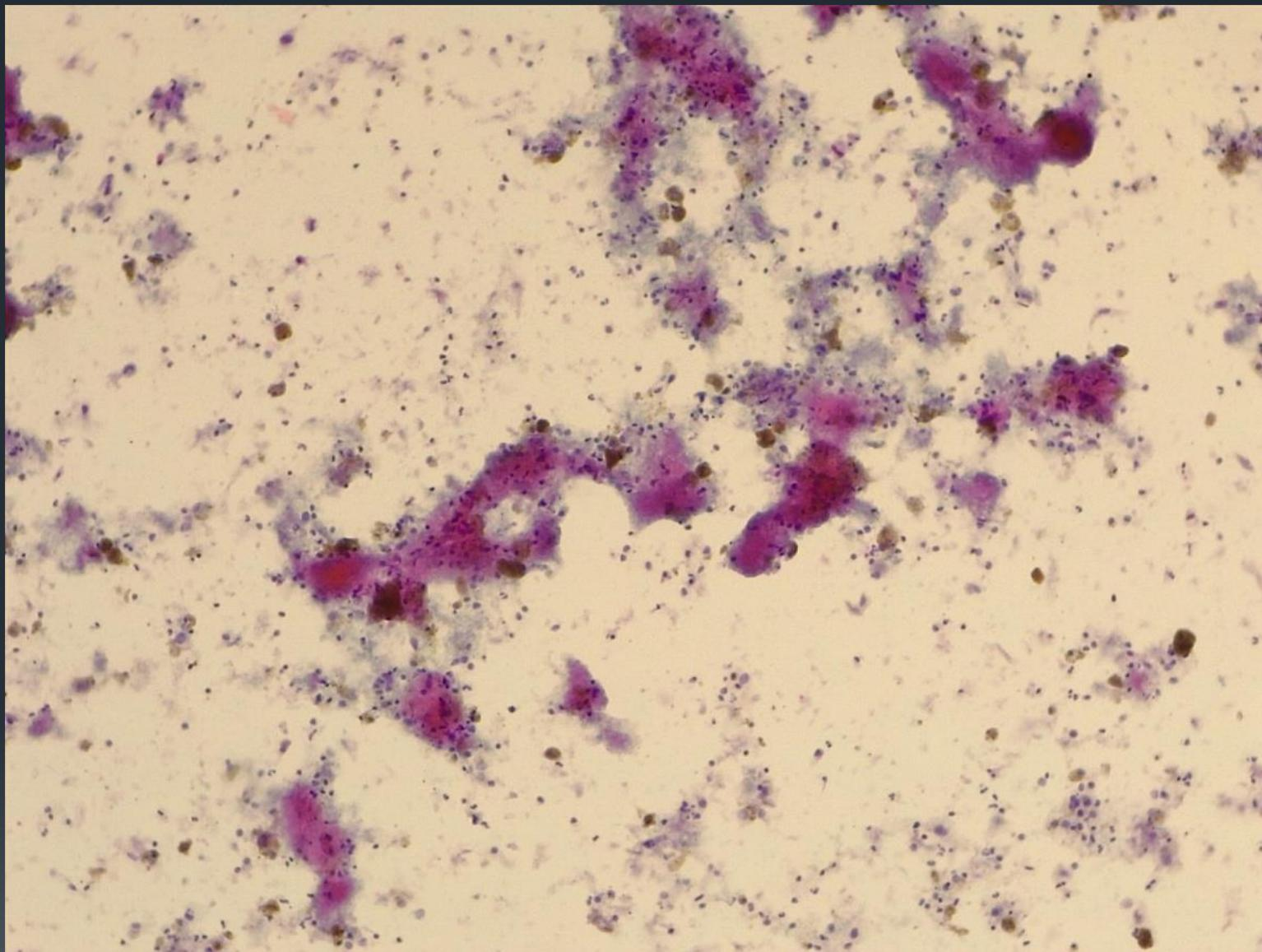

10X



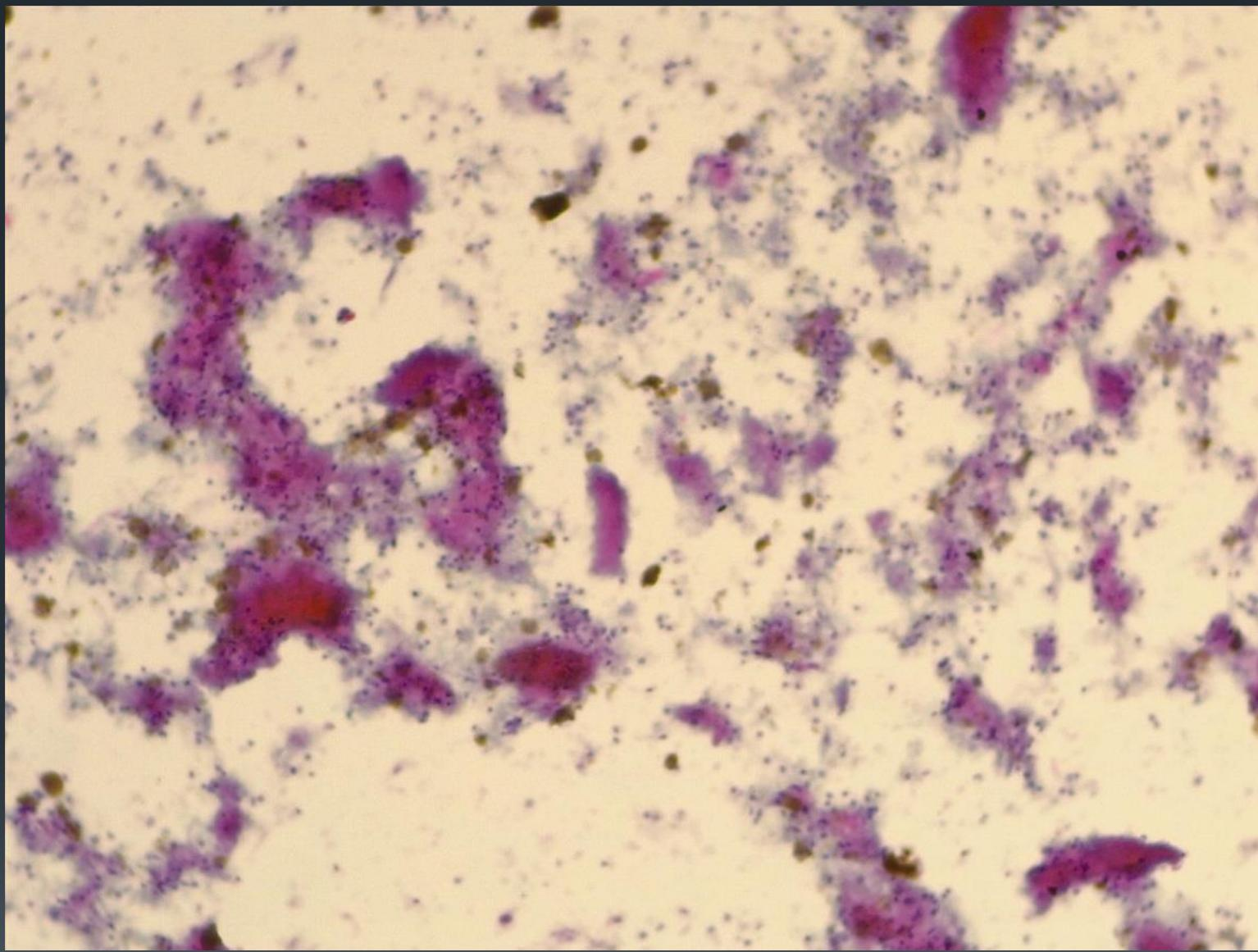

10X



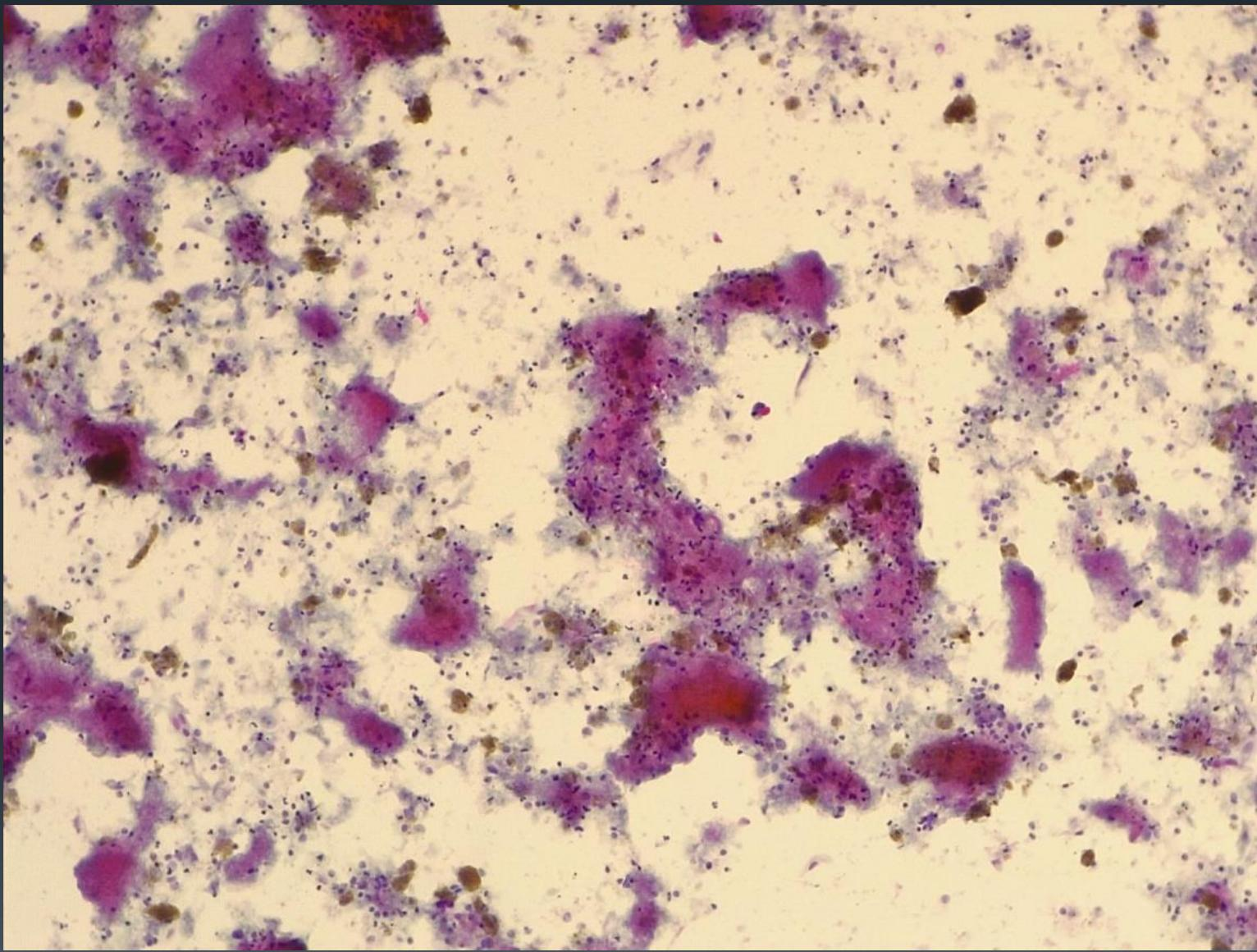

10X



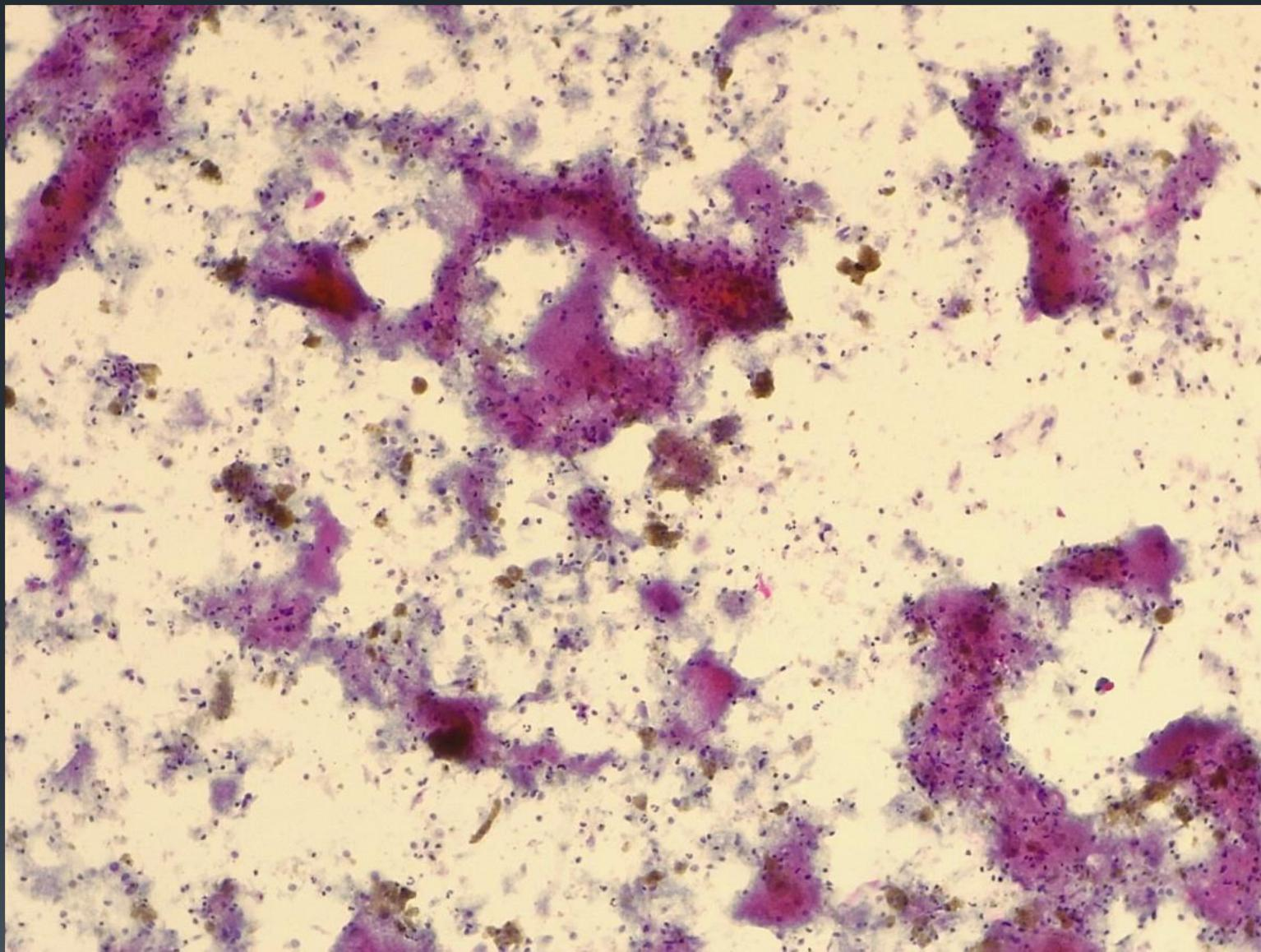

10X



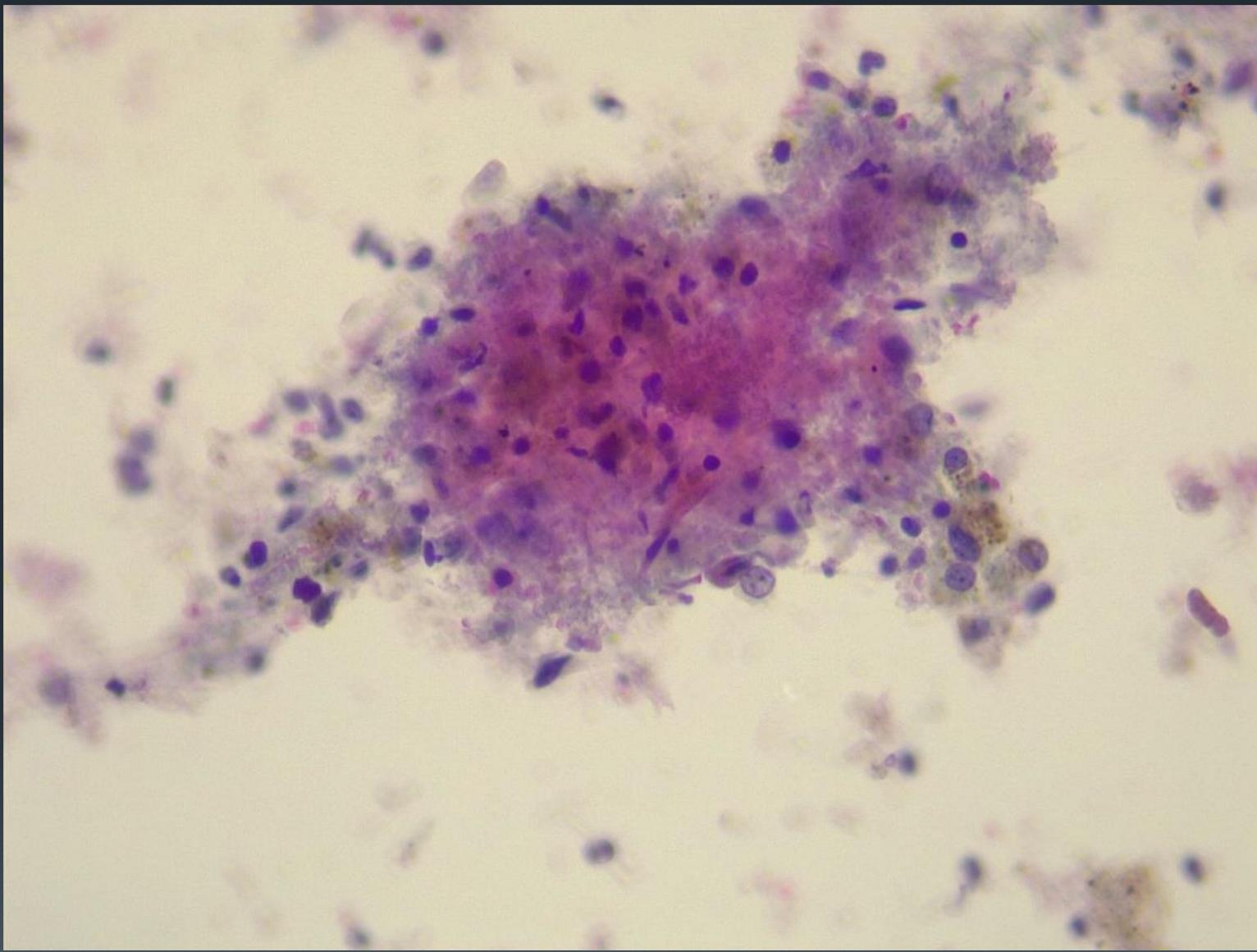

40X



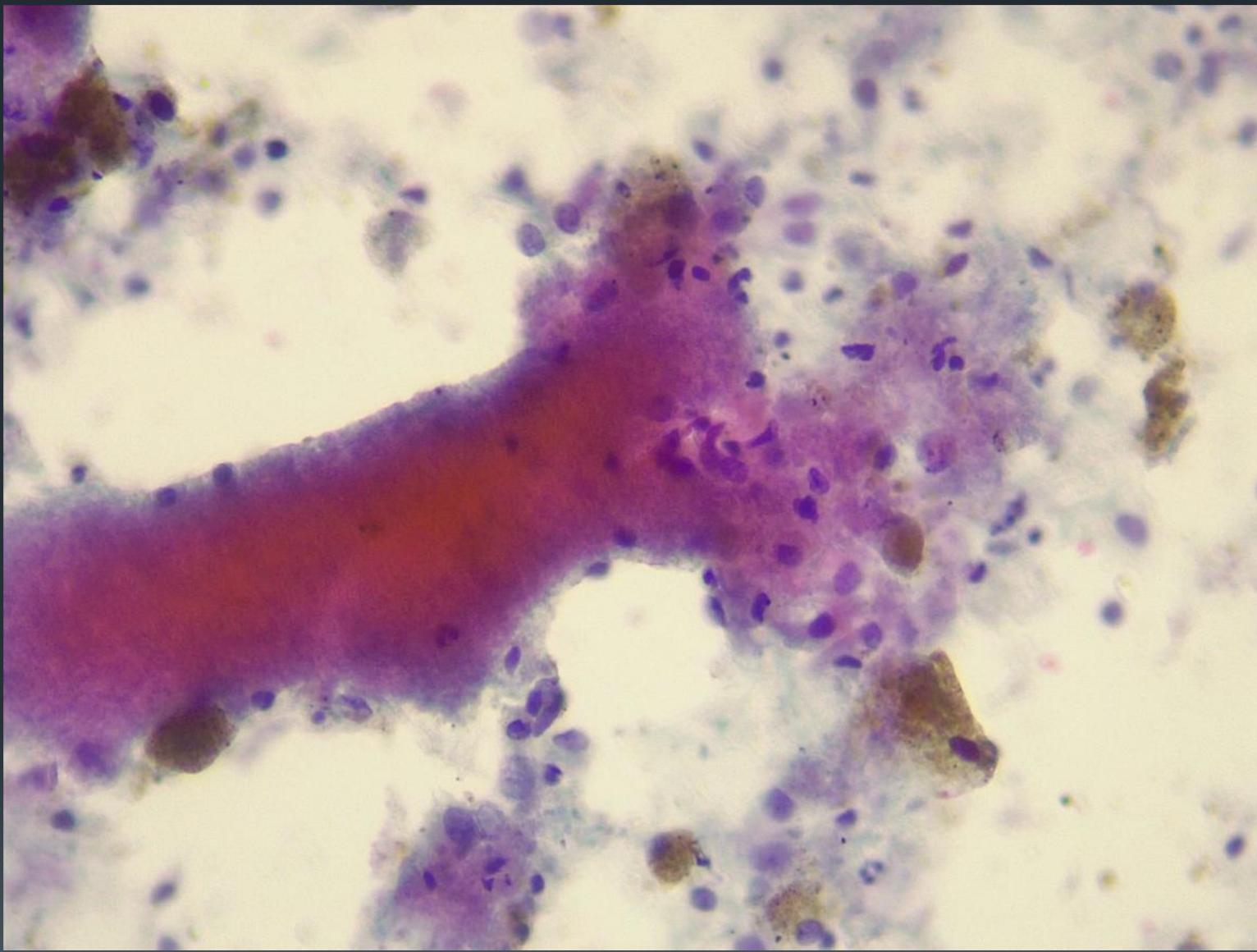

40X



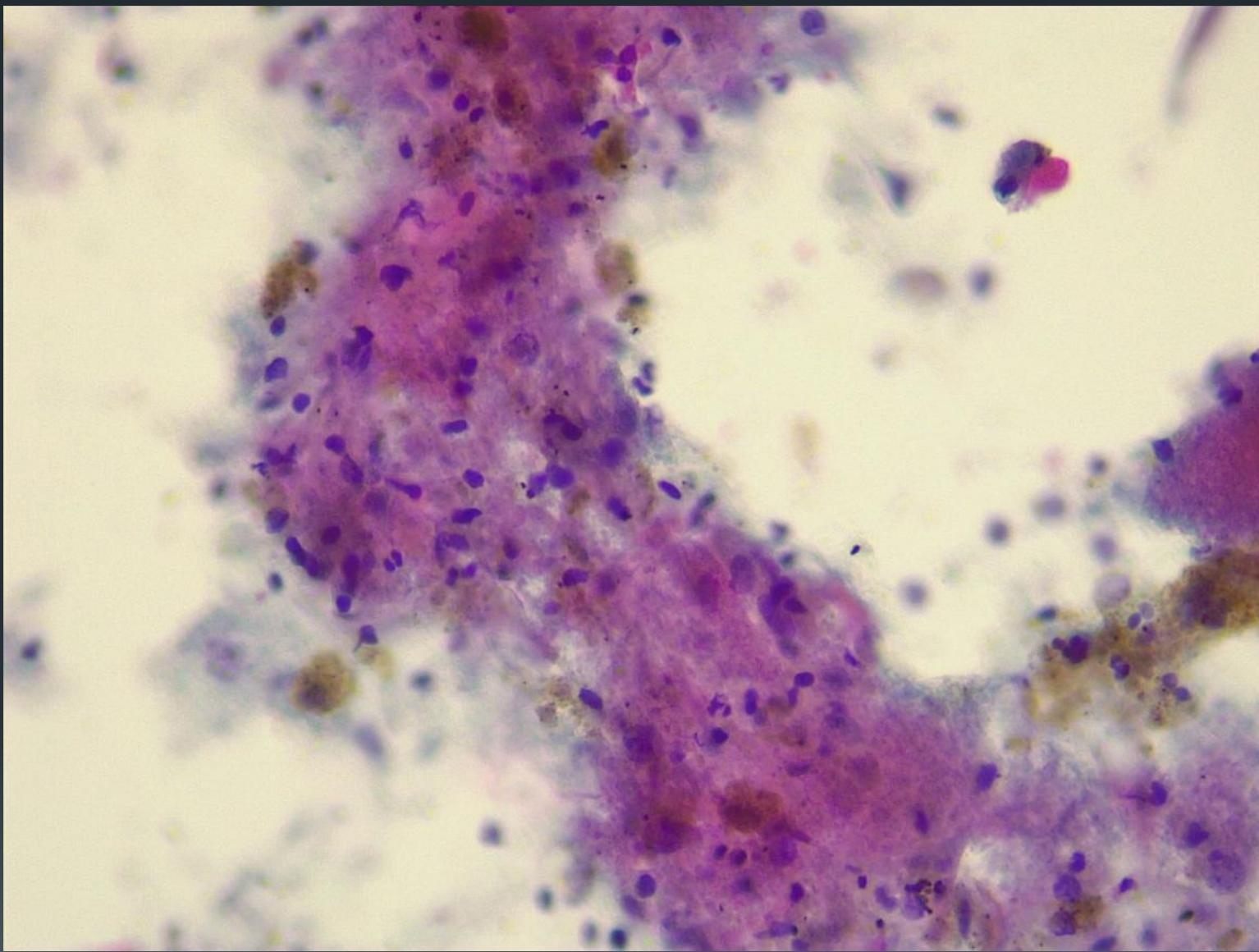

40X



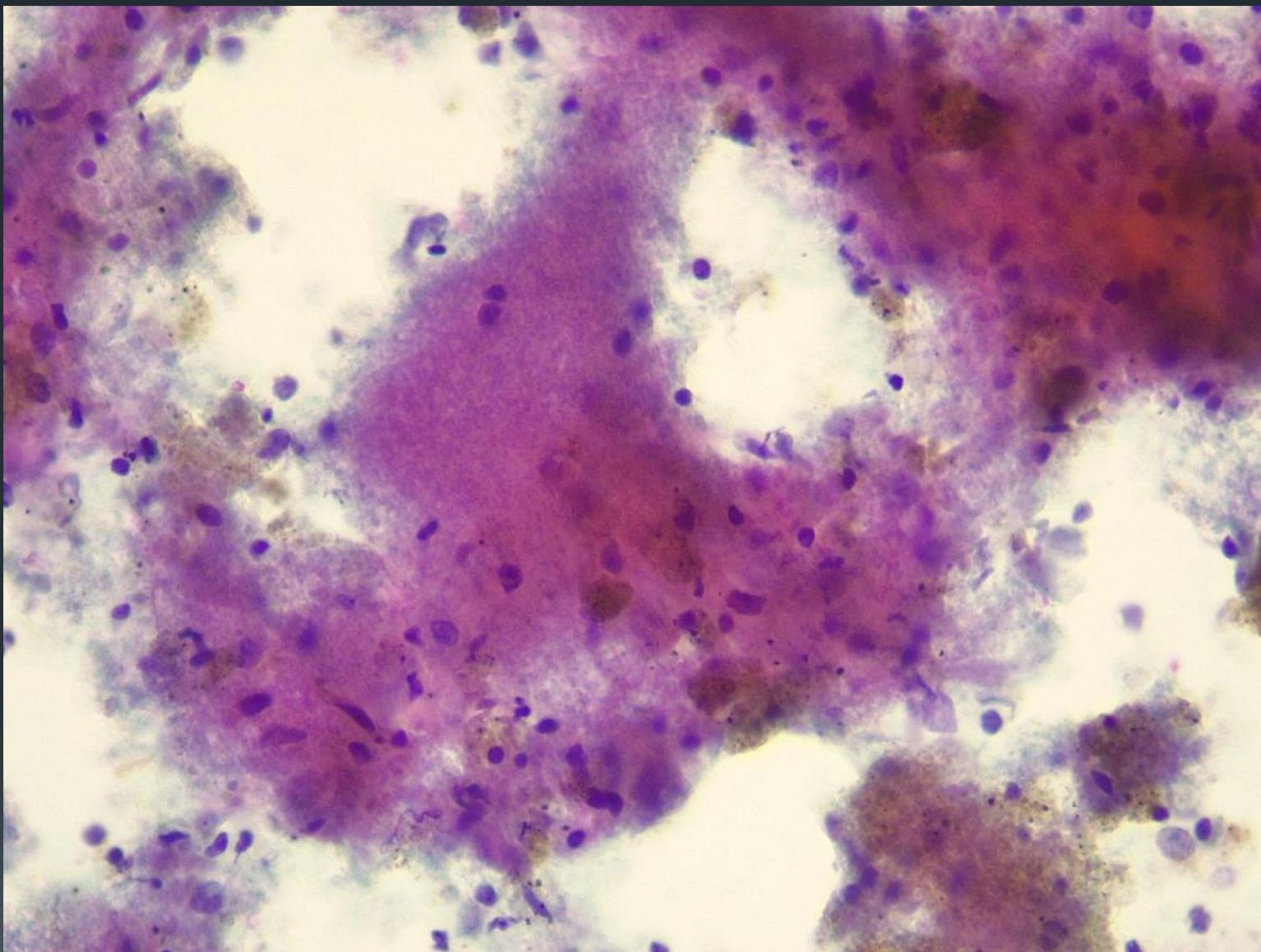

40X

DIAGNOSTIC OPTIONS

- A. Non small cell carcinoma,favor squamous cell carcinoma.
- B. Necrotizing granulomatous inflammation.
- C. Pulmonary alveolar proteinosis.
- D. Malignant lymphoma.
- E. Small cell carcinoma.